

<b>Patient Name</b>	<b>Mr. SHYAM LAL</b>	<b>Client Name</b>	Pushpanjali Hospital	<b>Specimen Received</b>	24-Aug-2019
<b>Age/Sex</b>	60 Years/Male	(Rewari)		<b>Specimen Type</b>	Tissue
<b>Patient ID</b>	011908240239			<b>Collection Date</b>	24-Aug-2019
<b>Specimen ID</b>	MOLQ/B-1620/19			<b>Report Date</b>	03-Sep-2019

## SURGICAL PATHOLOGY REPORT

Cornea with vitreous

### DIAGNOSIS

**Endothelamitis**



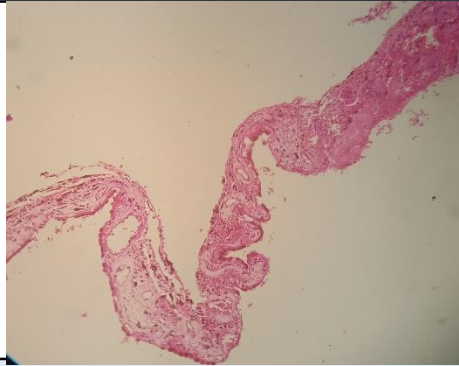

#### SPECIMEN

Cornea with vitreous

#### GROSS

Received multiple grayish white tissue piece, 2.3x2.2 cm in aggregate.

#### Microscopy

Section examined shows lining epithelium with melanin pigments, inflammatory cells composed (lymphocytes, polymorphs, plasma cells presence of Cyclitic membrane. No granuloma and no malignant cells seen.

**Note :** All biopsy specimen will be stored for 15 (fifteen) days, block and slides for 5 (five) years only from the time of receipt at the laboratory. No request, for any of the above, will be entertained after the due date.

#### Reference

- i) Rosai and Ackerman's Surgical Pathology.
- ii) Modern Surgical Pathology.

**Gulshan Yadav, MD**  
**Consultant Pathologist**