

Patient Name	Mrs. URMILA	Client Name	Arban Hospital	Specimen Received	29/08/19
Age/Sex	37 YRS/F			Specimen Type	Tissue
Patient ID	011908290285			Collection Date	29/08/19
Specimen ID	MOLQ/B-1655/19			Report Date	02/09/19

SURGICAL PATHOLOGY REPORT

Uterus with Cervix

DIAGNOSIS

Leiomyoma

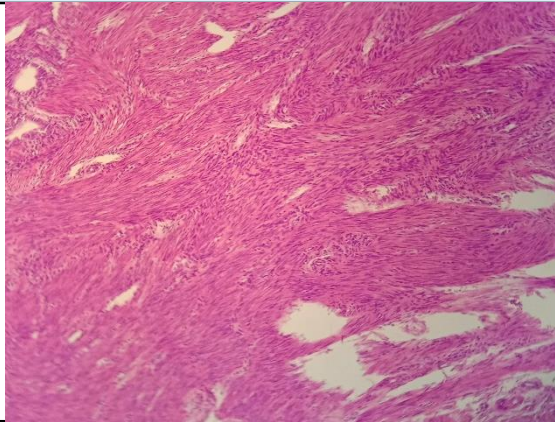

SPECIMEN

Uterus with Cervix

GROSS

Received 9.7x5.8cm cm uterus with cervix with multiple fibroid size 1.1x0.5x0.5cm.

Microscopy

Section examined shows

- 1)Endometrium with proliferative phase
- 2)Myometrium with muscle bundles
- 3)Cervix with mononuclear inflammatory cells
- 4)Fibroid with interlacing muscle bundles.

Note : All biopsy specimen will be stored for 15 (fifteen)days, block and slides for 5(five) years only from the time of receipt at the laboratory. No request ,for any of the above ,will be entertained after the due date.

Reference

- i) Rosai and Ackerman's Surgical Pathology.
- ii) Modern Surgical Pathology.

Gulshan Yadav, MD
Consultant Pathologist