

Patient Name	Mrs. SUSHILA	Client Name	Lalita Memorial Hospital	Specimen Received	28/08/19
Age/Sex	... Years/Female		Pvt. Ltd. (Rewari)	Specimen Type	Tissue
Patient ID	011908280359			Collection Date	28/08/19
Specimen ID	MOLQ/B-1648/19			Report Date	02/09/19

SURGICAL PATHOLOGY REPORT

Endometrium

DIAGNOSIS

Kindly Co-relate clinically and radiologically.

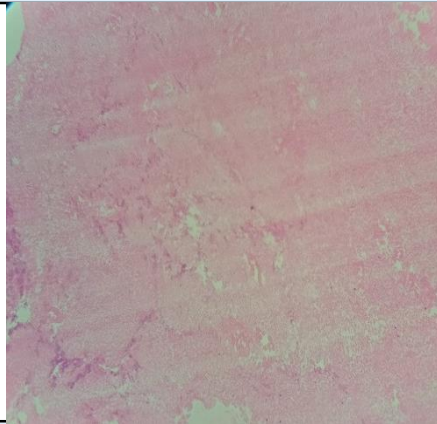

SPECIMEN

Endometrium

GROSS

Received multiple grayish white tissue piece.

Microscopy

Section examined shows autolytic changes in endometrial glands and stroma shows no cellular details.

No granuloma and no malignant cells seen.

Note : All biopsy specimen will be stored for 15 (fifteen) days, block and slides for 5 (five) years only from the time of receipt at the laboratory. No request, for any of the above, will be entertained after the due date.

Reference

- i) Rosai and Ackerman's Surgical Pathology.
- ii) Modern Surgical Pathology.



Gulshan Yadav, MD
Consultant Pathologist