

Patient Name	VIKAS	Client Name	Expert Healthcare Centre	Specimen Received	26/08/19
Age/Sex	30 YRS/M			Specimen Type	Tissue
Patient ID	011908260017			Collection Date	26/08/19
Specimen ID	MOLQ/B-1630/19			Report Date	02/09/19

SURGICAL PATHOLOGY REPORT

Sebaceous cyst

DIAGNOSIS

Infected sebaceous cyst.

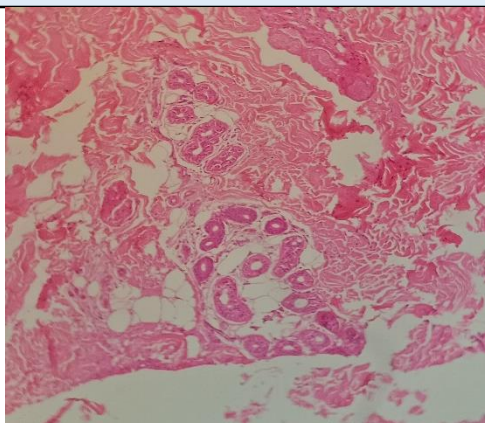

SPECIMEN

Sebaceous cyst

GROSS

Received 4.4x3.6cm grayish white tissue piece with skin attached cut section shows necrotic area.

Microscopy

Section examined shows squamous lining epithelium with round nucleus with Parakeratosis, fibrocollagenous tissue lymphocytes, plasma cells and polymorphs and mature adipose cells and hair follicle and glands with multinucleated giant cells.

Note : All biopsy specimen will be stored for 15 (fifteen)days, block and slides for 5(five) years only from the time of receipt at the laboratory. No request ,for any of the above ,will be entertained after the due date.

Reference

- i) Rosai and Ackerman's Surgical Pathology.
- ii) Modern Surgical Pathology.

Gulshan Yadav, MD
Consultant Pathologist