

Patient Name Mr. HARVENDER SINGH	Client Name Umkal Hospital	Specimen Received 25-08-2019
Age/Sex 48 Years/Male		Specimen Type Tissue
Patient ID 011908250001		Collection Date 25-08-2019
Specimen ID MOLQ/B-1625/19		Report Date 30-08-2019

SURGICAL PATHOLOGY REPORT

Fistula in anorectal lesion.

DIAGNOSIS

Non specific inflammation.

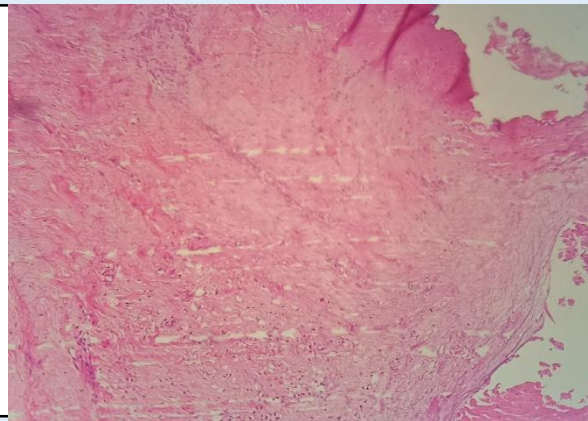

SPECIMEN

Fistula in anorectal lesion.

GROSS

Received 1x1cm grayish white tissue piece.

Microscopy

Section examined shows squamous lining epithelium with round nucleus, fibro collagenous tissue, Inflammatory cells.

No granuloma and no malignant cells.

Note : All biopsy specimen will be stored for 15 (fifteen)days, block and slides for 5(five) years only from the time of receipt at the laboratory. No request ,for any of the above ,will be entertained after the due date.

Reference

- i) Rosai and Ackerman's Surgical Pathology.
- ii) Modern Surgical Pathology.

**Gulshan Yadav, MD
Consultant Pathologist**