

Patient Name	Mr. SHER SINGH	Client Name	Pushpanjali Hospital (Rewari)	Specimen Received	21-Aug-2019
Age/Sex	76 Years/Male	Client Code	MolQ1789CM	Specimen Type	Tissue
Patient ID	011908210307	Ref. Doctor		Collection Date	21-Aug-2019
Specimen ID	MOLQ/B-1591/19			Report Date	26-Aug-2019

SURGICAL PATHOLOGY REPORT

TURP Chips

DIAGNOSIS

BENIGN PROSTATIC HYPERPLASIA



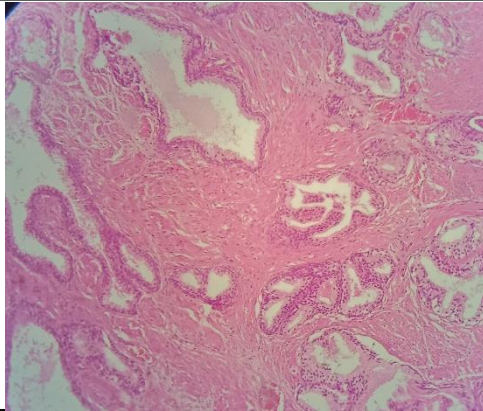

SPECIMEN

TURP Chips

GROSS

Received multiple grayish white tissue piece, 4x5 cm in aggregate.

Microscopy

- Section examined shows bilayered prostatic glands with columnar lining epithelium and with small round to oval nucleus surrounded by large number of fibrocollagenous tissue and mononuclear inflammatory cell.

No granuloma seen. No malignant cells seen.

Note : All biopsy specimen will be stored for 15 (fifteen) days, block and slides for 5 (five) years only from the time of receipt at the laboratory. No request, for any of the above, will be entertained after the due date.

Reference

- Rosai and Ackerman's Surgical Pathology.
- Modern Surgical Pathology.

**Gulshan Yadav, MD
Consultant Pathologist**