

Patient Name	Mr. DEVIDAN	Client Name	Umkal Hospital	Specimen Received	20/08/19
Age/Sex	66 Years/Male			Specimen Type	Tissue
Patient ID	011908200189			Collection Date	20/08/19
Specimen ID	MOLQ/B-1588/19			Report Date	26/08/19

SURGICAL PATHOLOGY REPORT

TURP Chips.

DIAGNOSIS

BENIGN PROSTATIC HYPERPLASIA



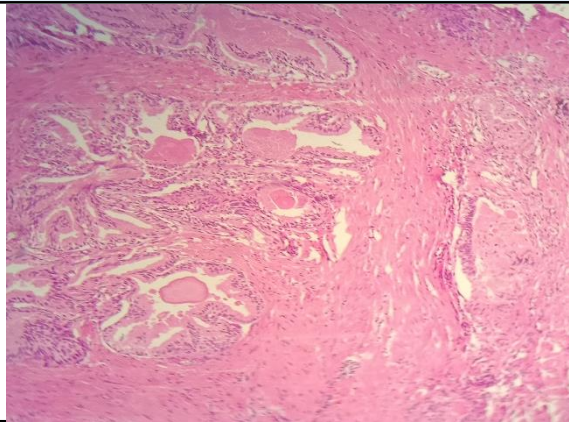

SPECIMEN

TURP Chips

GROSS

Received multiple grayish white tissue piece, 3x2 cm in aggregate.

Microscopy

Section examined shows bilayered prostatic glands with columnar lining epithelium and with small round to oval nucleus surrounded by large number of fibrocollagenous tissue and mononuclear inflammatory cell.

No granuloma seen. No malignant cells seen.

Note : All biopsy specimen will be stored for 15 (fifteen) days, block and slides for 5 (five) years only from the time of receipt at the laboratory. No request, for any of the above, will be entertained after the due date.

Reference

- i) Rosai and Ackerman's Surgical Pathology.
- ii) Modern Surgical Pathology.

Gulshan Yadav, MD
Consultant Pathologist