

Patient Name	RAMESHWARI	Client Name	Vedic Hospital	Specimen Received	17/08/19
Age/Sex	80 YRS/F			Specimen Type	Tissue
Patient ID	011908170175			Collection Date	17/08/19
Specimen ID	MOLQ/B-1556-19			Report Date	20/08/19

SURGICAL PATHOLOGY REPORT Rectal Polyp

DIAGNOSIS

SKIN TAG

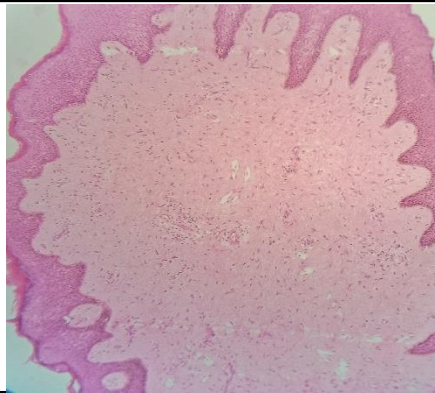

SPECIMEN

Rectal Polyp

GROSS

Received two grayish white tissue piece 1x1.5 cm in aggregate.

Microscopy

Section examined shows squamous lining epithelium with round nucleus. Deeper tissue shows fibrocollagenous tissue and blood vessels.

No granuloma seen. No malignant cells seen.

Note : All biopsy specimen will be stored for 15 (fifteen)days, block and slides for 5(five) years only from the time of receipt at the laboratory. No request ,for any of the above ,will be entertained after the due date.

Reference

- i) Rosai and Ackerman's Surgical Pathology.
- ii) Modern Surgical Pathology.



Gulshan Yadav, MD
Consultant Pathologist