

Patient Name	Mrs. ANURADHA	Client Name	Path Star Diagnostic, Delhi	Specimen Received	12-Jul-2019
Age/Sex	30 Years/Female			Specimen Type	Tissue
Patient ID	011908120237			Collection Date	12-Jul-2019
Specimen ID	MOLQ/B-1547/19			Report Date	16-Jul-2019 9

SURGICAL PATHOLOGY REPORT

Fibroid

LEIOMYOMA

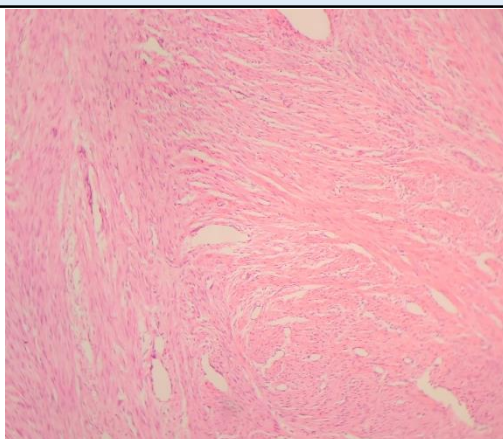

SPECIMEN

Fibroid

GROSS

Received 5x3.8 cm grayish white tissue piece.

Microscopy

1. Section examined shows interlacing muscle bundles.
2. No granuloma seen. No malignant cells seen.

Note : All biopsy specimen will be stored for 15 (fifteen) days, block and slides for 5 (five) years only from the time of receipt at the laboratory. No request for any of the above, will be entertained after the due date.

Reference

- i) Rosai and Ackerman's Surgical Pathology.
- ii) Modern Surgical Pathology.



Gulshan Yadav, MD
Consultant Pathologist