

Patient Name	Mrs. SAROJ	Client Name	Galaxy Care Diagnostics, Palwal	Specimen Received	10-Aug-2019
Age/Sex	43 Years/Female			Specimen Type	Tissue
Patient ID	011908100239			Collection Date	10-Aug-2019
Specimen ID	MOLQ/B-1539-19			Report Date	16-Aug-2019

SURGICAL PATHOLOGY REPORT

Fibroid with Uterus.

DIAGNOSIS

CHRONIC CERVICITIS

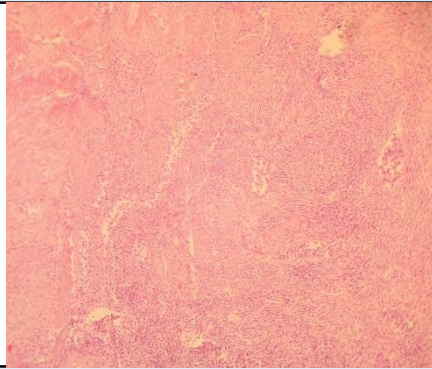

SPECIMEN

Fibroid with Uterus.

Microscopy

Section examined shows

- 1) Endometrium with proliferative phase
- 2) Myometrium with muscle bundles
- 3) Cervix with mononuclear inflammatory cells and Nabothian Cyst
- 4) Ovary with Luteal Cyst and tube unremarkable
- 5) Other ovary with Luteal Cyst and tube unremarkable

Note : All biopsy specimen will be stored for 15 (fifteen) days, block and slides for 5 (five) years only from the time of receipt at the laboratory. No request, for any of the above, will be entertained after the due date.

Reference

- i) Rosai and Ackerman's Surgical Pathology.
- ii) Modern Surgical Pathology.

GROSS

Received 7.5x6 cm uterus with cervix with bilateral adnexa. Ovary size 3x2 cm, 2x2 cm. No fibroid was observed.

Gulshan Yadav, MD
Consultant Pathologist