

Patient Name	Mr. GAURAV YADAV	Client Name	Malhotra Diagnostics	Specimen Received	09/08/19
Age/Sex	23 Years/Male			Specimen Type	Tissue
Patient ID	011908090317			Collection Date	09/08/19
Specimen ID	MOLQ/B-1529/19			Report Date	14/08/19

SURGICAL PATHOLOGY REPORT

Sebaceous cyst right leg.

DIAGNOSIS

Sebaceous Cyst.

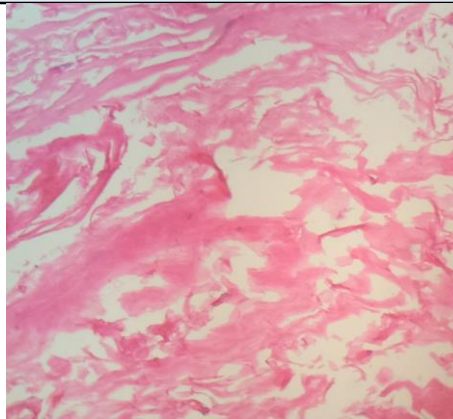

SPECIMEN

Sebaceous cyst right leg.

GROSS

Received 3x2cm grayish white tissue piece cut section shows mucoid material

Microscopy

Section examined shows squamous lining epithelium with round oval nucleus with flate in flase and parakeratosis and keratosis. deeper tissue fibro collagenous tissue, blood vessels , adipose cells.

No granuloma and no malignant cells seen.

Note : All biopsy specimen will be stored for 15 (fifteen)days, block and slides for 5(five) years only from the time of receipt at the laboratory. No request ,for any of the above ,will be entertained after the due date.

Reference

- i) Rosai and Ackerman's Surgical Pathology.
- ii) Modern Surgical Pathology.



Gulshan Yadav, MD
Consultant Pathologist