

<b>Patient Name</b>	<b>Mr. KARMBIR SINGH</b>	<b>Client Name</b>	Asian Diagnostic Centre	<b>Specimen Received</b>	08/08/19
<b>Age/Sex</b>	66 Years/Male			<b>Specimen Type</b>	Tissue
<b>Patient ID</b>	011908080255			<b>Collection Date</b>	08/08/19
<b>Specimen ID</b>	MOLQ/B-1518/19			<b>Report Date</b>	14/08/19

## SURGICAL PATHOLOGY REPORT

forniers gangrene

### DIAGNOSIS

infective lesion ( suggestive of forniers changes.)

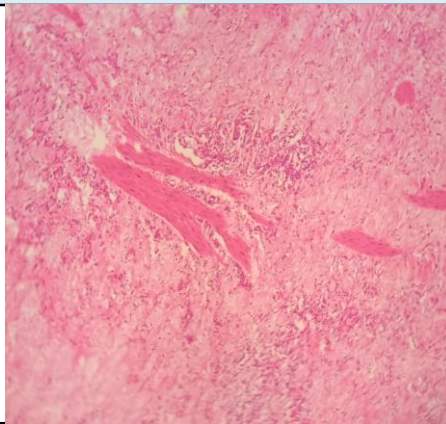

#### SPECIMEN

forniers gangrene

#### GROSS

Received autolytic 9x5cm grayish white tissue piece.

#### Microscopy

Section examined shows muscle bundles, fibro collagenous tissue and heavy inflammatory cells( lymphocytes , plasma cells)

**Note :** All biopsy specimen will be stored for 15 (fifteen)days, block and slides for 5(five) years only from the time of receipt at the laboratory. No request ,for any of the above ,will be entertained after the due date.

#### Reference

- i) Rosai and Ackerman's Surgical Pathology.
- ii) Modern Surgical Pathology.

A handwritten signature in black ink, appearing to read 'Gulshan', written over a light blue rectangular background.

**Gulshan Yadav, MD**  
Consultant Pathologist