

Patient Name Mr. LALAN KUMAR
Age/Sex 18 Years/Male
Patient ID 011908080244
Specimen ID MOLQ/B-1520-19

Client Name Polaris Hospital,
Gurgaon

Specimen Received 08-Aug-2019
Specimen Type Tissue
Collection Date 08-Aug-2019
Report Date 14-Aug-2019

SURGICAL PATHOLOGY REPORT

Right Knee (Fibrous Dysplasia / Aneurysmal Bone Cyst / Cystic lesion)

DIAGNOSIS

ANEURYSMAL BONE CYST.

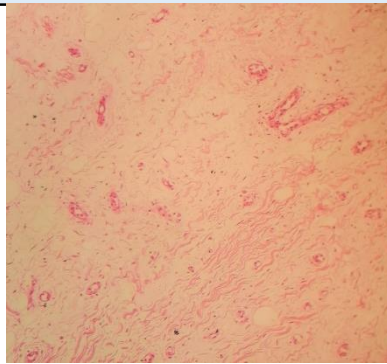

SPECIMEN

Right Knee (Fibrous Dysplasia /
Aneurysmal Bone Cyst / Cystic lesion)

GROSS

Received multiple grayish white tissue piece.

Microscopy

1. Section examined shows hemorrhagic areas with spindle cells with round to oval nucleus, fibrocollagenous tissue and blood vessels.
2. Few areas shows Woven Bone.
No granuloma seen.
3. No malignant cells seen.

Note : All biopsy specimen will be stored for 15 (fifteen) days, block and slides for 5 (five) years only from the time of receipt at the laboratory. No request, for any of the above, will be entertained after the due date.

Reference

- i) Rosai and Ackerman's Surgical Pathology.
- ii) Modern Surgical Pathology.



Gulshan Yadav, MD
Consultant Pathologist

Report generated at MolQ Laboratory, Gurgaon