

Patient Name	Mrs. RAJWATI	Client Name	Civil Hospital Sec-10,	Specimen Received	08-Aug-2019
Age/Sex	47 Years/Female		Gurgaon	Specimen Type	Tissue
Patient ID	011908020287			Collection Date	08-Aug-2019
Specimen ID	MOLQ/B-1480/19			Report Date	12-Aug-2019

SURGICAL PATHOLOGY REPORT

Uterus with Cervix

DIAGNOSIS

CHRONIC CERVICITIS

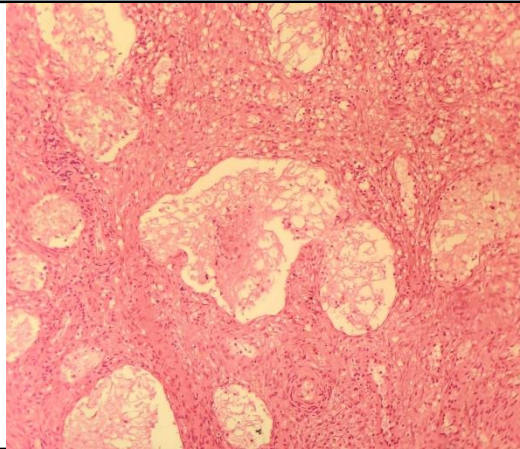

SPECIMEN

Uterus with Cervix

GROSS

Received 9x4.9 cm uterus with cervix.

Microscopy

Section examined shows

- 1)Endometrium with proliferative phase
- 2)Myometrium with muscle bundles
- 3)Cervix with mononuclear inflammatory cells

Note : All biopsy specimen will be stored for 15 (fifteen)days, block and slides for 5(five) years only from the time of receipt at the laboratory. No request ,for any of the above ,will be entertained after the due date.

Reference

- i) Rosai and Ackerman's Surgical Pathology.
- ii) Modern Surgical Pathology.


Gulshan Yadav, MD
Consultant Pathologist