

Patient Name	Mr. PARMOD KUMAR	Specimen Received	08-Aug-2019
Age/Sex	50 Years/Male	Specimen Type	Tissue
Patient ID	011908080084	Collection Date	08-Aug-2019
Specimen ID	MOLQ/B-1521-19	Report Date	12-Aug-2019
Client Name	Lifeaid Wellness Centre, Gurgaon		

SURGICAL PATHOLOGY REPORT

L5-S1 Discectomy

DIAGNOSIS

DISC MATERIAL CONFIRMED

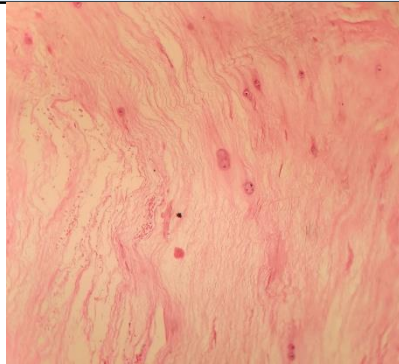

SPECIMEN

L5-S1 Discectomy

GROSS

Received multiple greyish white tissue piece.

Microscopy

1. Section examined shows fibrocollagenous tissue and cartilage.
2. No granuloma seen. No malignant cells seen.

Note : All biopsy specimen will be stored for 15 (fifteen)days, block and slides for 5(five) years only from the time of receipt at the laboratory. No request ,for any of the above ,will be entertained after the due date.

Reference

- i) Rosai and Ackerman's Surgical Pathology.
- ii) Modern Surgical Pathology.

Gulshan Yadav, MD
Consultant Pathologist