

**Patient Name** AAMINA BANO O LADGOO  
**Age/Sex** 65 YRS/F  
**Patient ID** 011908030414  
**Specimen ID** MOLQ/B-1499/19

**Client Name** Parry Health Services,  
Jammu & Kashmir

**Specimen Received** 04/08/19  
**Specimen Type** Tissue  
**Collection Date** 04/08/19  
**Report Date** 09/08/19

## SURGICAL PATHOLOGY REPORT

### Gluteal

#### DIAGNOSIS

**Fibro Lipoma.**

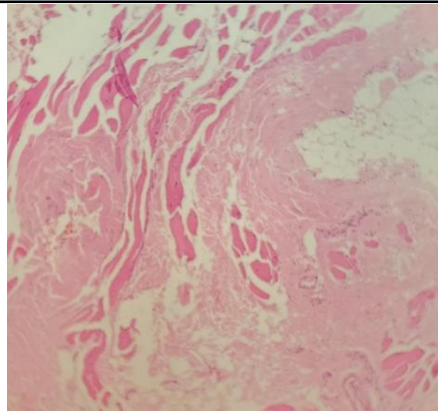

#### SPECIMEN

Gluteal

#### GROSS

Received 8x6.5cm grayish white tissue piece cut section shows 4x2cm necrotic area.


#### Microscopy

Section examined shows mature adipose cells fibro collagenous tissue and inflammatory cells. No granuloma and no malignant cells seen.

**Note :** All biopsy specimen will be stored for 15 (fifteen)days, block and slides for 5(five) years only from the time of receipt at the laboratory. No request ,for any of the above ,will be entertained after the due date.

#### Reference

- i) Rosai and Ackerman's Surgical Pathology.
- ii) Modern Surgical Pathology.



**Gulshan Yadav, MD**  
Consultant Pathologist