

Patient Name AAMINA BANO O LADGOO
Age/Sex 65 YRS/F
Patient ID 011908030414
Specimen ID MOLQ/B-1499/19

Client Name Parry Health Services,
Jammu & Kashmir

Specimen Received 04/08/19
Specimen Type Tissue
Collection Date 04/08/19
Report Date 09/08/19

SURGICAL PATHOLOGY REPORT

Gluteal swelling

DIAGNOSIS

Fibro Lipoma.

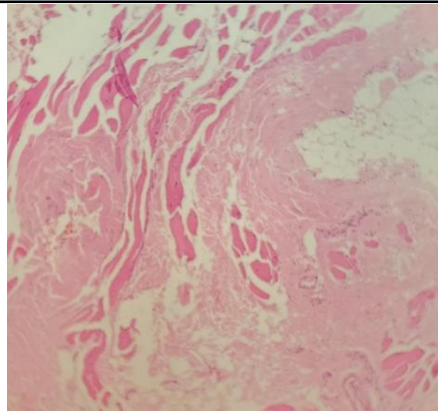

SPECIMEN

Gluteal swelling

GROSS

Received 8x6.5cm grayish white tissue piece cut section shows 4x2cm necrotic area.


Microscopy

Section examined shows mature adipose cells fibro collagenous tissue and inflammatory cells. No granuloma and no malignant cells seen.

Note : All biopsy specimen will be stored for 15 (fifteen)days, block and slides for 5(five) years only from the time of receipt at the laboratory. No request ,for any of the above ,will be entertained after the due date.

Reference

- i) Rosai and Ackerman's Surgical Pathology.
- ii) Modern Surgical Pathology.



Gulshan Yadav, MD
Consultant Pathologist