

Patient Name	Mrs. GULSHANA / KADIPORA	Client Name	Patients Care Clinical Laboratory, Jammu & Kashmir	Specimen Received	02-Aug-2019
Age/Sex	45 Years/Female			Specimen Type	Tissue
Patient ID	011908010291			Collection Date	02-Aug-2019
Specimen ID	MOLQ/B-1485/19			Report Date	06-Aug-2019

SURGICAL PATHOLOGY REPORT

GALL BLADDER.

DIAGNOSIS

CHOLECYSTITIS.

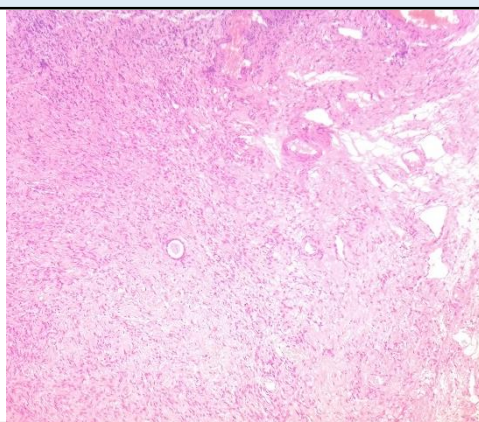

SPECIMEN

Gall Bladder.

GROSS

Received 4.8x2.9 cm long gall bladder already cut open without stones.

Microscopy

1. Section examined shows ulcerative mucosa and Rokitansky-Aschoff sinuses (irregularly shaped tubular structures lined by cuboidal lining epithelium with round to oval nucleus) with fibrocollagenous tissue and inflammatory cells (lymphocytes).

Note : All biopsy specimen will be stored for 15 (fifteen) days, block and slides for 5 (five) years only from the time of receipt at the laboratory. No request for any of the above will be entertained after the due date.

Reference

- i) Rosai and Ackerman's Surgical Pathology.
- ii) Modern Surgical Pathology.

**Gulshan Yadav, MD
Consultant Pathologist**