

Patient Name	Ms. ULFAT JAN 10158	Specimen Received	02-Aug-2019
Age/Sex	25 Years/Female	Specimen Type	Tissue
Patient ID	011908010290	Collection Date	02-Aug-2019
Specimen ID	MOLQ/B-1486-19	Report Date	06-Aug-2019
Client Name	Patients Care Clinical Laboratory, Jammu & Kashmir		

SURGICAL PATHOLOGY REPORT
Right Breast (Fibroadenoma)

DIAGNOSIS

BENIGN BREAST LESION



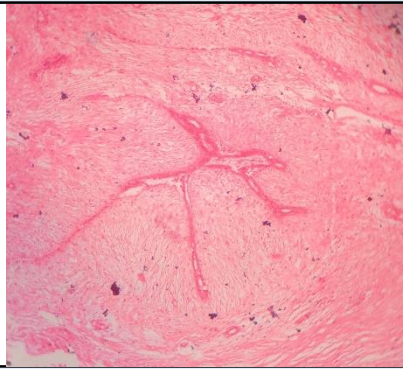

SPECIMEN

Right Breast
(Fibroadenoma)

Microscopy

1. Section examined shows cystically ducts with cuboidal epithelium with small round nucleus surrounded by fibro collagenous tissue.
2. No granuloma seen. No malignant cells seen.

Note : All biopsy specimen will be stored for 15 (fifteen)days, block and slides for 5(five) years only from the time of receipt at the laboratory. No request ,for any of the above ,will be entertained after the due date.

GROSS

Received 3x2.1 cm greyish white tissue piece.

Reference

- i) Rosai and Ackerman's Surgical Pathology.
- ii) Modern Surgical Pathology.

Gulshan Yadav, MD
Consultant Pathologist