

**Patient Name** Mrs. NEELAM-35617  
**Age/Sex** 28 Years/Female  
**Patient ID** 011907300301  
**Specimen ID** MOLQ/B-1468-19

**Client Name** Pushpanjali Hospital (Rewari)

**Specimen Received** 30-Jul-2019  
**Specimen Type** Tissue  
**Collection Date** 30-Jul-2019  
**Report Date** 05-Aug-2019

## SURGICAL PATHOLOGY REPORT

### Right Breast Lump

#### DIAGNOSIS

#### FIBROADENOMA WITH MILD ATYPIA

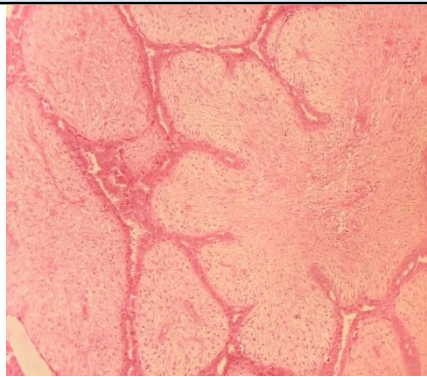

#### SPECIMEN

Right Breast Lump

#### GROSS

Received 3x4 cm greyish white tissue piece.


#### Microscopy

1. Section examined shows ducts with cuboidal epithelium with small round nucleus, however, few areas shows mild atypia and anisonucleosis surrounded by fibro collagenous tissue.
2. No granuloma seen. No malignant cells seen.

**Note :** All biopsy specimen will be stored for 15 (fifteen)days, block and slides for 5(five) years only from the time of receipt at the laboratory. No request ,for any of the above ,will be entertained after the due date.

#### Reference

- i) Rosai and Ackerman's Surgical Pathology.
- ii) Modern Surgical Pathology.



**Gulshan Yadav, MD**  
Consultant Pathologist