

Patient Name Ms. SEEMA
Age/Sex 28 Years/Female
Patient ID 011907290046
Specimen ID MOLQ/B-1454-19

Client Name Aravali Hospital

Specimen Received 29-Jul-2019
Specimen Type Tissue
Collection Date 29-Jul-2019
Report Date 05-Aug-2019

SURGICAL PATHOLOGY REPORT

Tag of Vaginal Wall

DIAGNOSIS

VAGINAL TAG

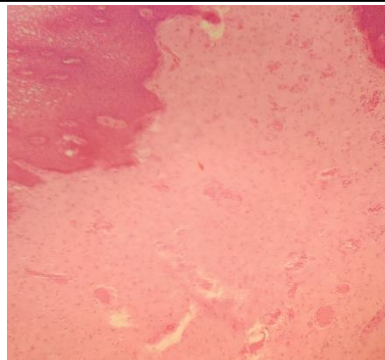

SPECIMEN

Tag of Vaginal Wall

GROSS

Received 1x2 cm grayish white tissue piece.

Microscopy

1. Section examined shows squamous lining epithelium with round to oval nucleus, fibrocollagenous tissue, blood vessels and few inflammatory cells.
2. No granuloma seen. No malignant cells seen.

Note : All biopsy specimen will be stored for 15 (fifteen)days, block and slides for 5(five) years only from the time of receipt at the laboratory. No request ,for any of the above ,will be entertained after the due date.

Reference

- i) Rosai and Ackerman's Surgical Pathology.
- ii) Modern Surgical Pathology.



Gulshan Yadav, MD
Consultant Pathologist