

<b>Patient Name</b>	<b>Mrs. LAXMI</b>	<b>Client Name</b>	Welcome Hospital Delhi, New Delhi	<b>Specimen Received</b>	29-Jul-2019
<b>Age/Sex</b>	50 Years/Female			<b>Specimen Type</b>	Tissue
<b>Patient ID</b>	011907290143			<b>Collection Date</b>	29-Jul-2019
<b>Specimen ID</b>	MOLQ/B-1457/19			<b>Report Date</b>	02-Aug-2019

## SURGICAL PATHOLOGY REPORT

### GALL BLADDER.

#### DIAGNOSIS

#### CHOLECYSTITIS AND CHOLELITHIASIS.



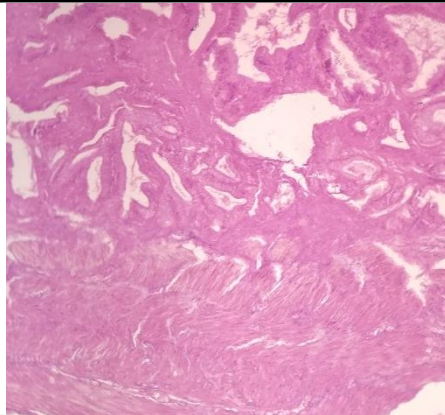

#### SPECIMEN

Gall Bladder.

#### GROSS

Received 6.4x2.8cm Long Gall Bladder. Cut section shows Tiny Stones. And Wall Thickness 0.7cm

#### Microscopy

- Section examined shows ulcerative mucosa and Rokitansky-Aschoff sinuses (irregularly shaped tubular structures lined by cuboidal lining epithelium with round to oval nucleus) with fibro collagenous tissue and inflammatory cells (lymphocytes).

**Note :** All biopsy specimen will be stored for 15 (fifteen) days, block and slides for 5 (five) years only from the time of receipt at the laboratory. No request ,for any of the above will be entertained after the due date.

#### Reference

- Rosai and Ackerman's Surgical Pathology.
- Modern Surgical Pathology.

**Gulshan Yadav, MD**  
Consultant Pathologist