

Patient Name	Mrs. SHEELA	Client Name:	Civil Hospital Sec-10,	Specimen Received	29-Jul-2019
Age/Sex	50 Years/Female		Gurgaon	Specimen Type	Tissue
Patient ID	011907290115			Collection Date	29-Jul-2019
Specimen ID	MOLQ/B-1455-19			Report Date	02-Aug-2019

SURGICAL PATHOLOGY REPORT

Non-Healing Ulcer (? Marjolin's Ulcer)

DIAGNOSIS

INFLAMMATION WITH GRANULATION TISSUE WITH ATYPICAL EPITHELIAL LINING.

Advised: Deeper Biopsy For Further Confirmatory Diagnosis With Immunohistochemistry Study.



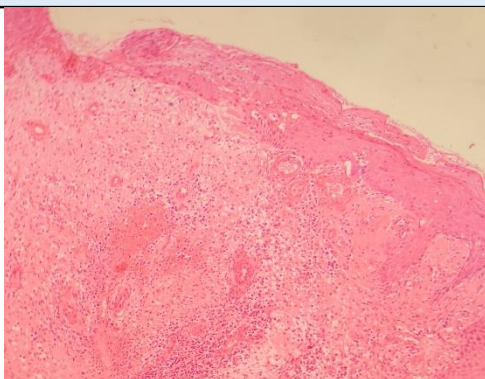

SPECIMEN

Non-Healing Ulcer (? Marjolin's Ulcer)

Microscopy

- Section examined shows squamous lining epithelium with round to oval nucleus. Few areas in the epithelium shows atypia (altered nuclear : cytoplasmic ratio, hyperchromasia and prominent nucleoli).
- Deeper tissue shows inflammatory cells (lymphocytes and plasma cells), fibrocollagenous tissue and blood vessels.

GROSS

Received multiple grayish white tissue piece, 5x4 cm in aggregate.

Note : All biopsy specimen will be stored for 15 (fifteen)days, block and slides for 5(five) years only from the time of receipt at the laboratory. No request ,for any of the above ,will be entertained after the due date.

Reference

- Rosai and Ackerman's Surgical Pathology.
- Modern Surgical Pathology.

Gulshan Yadav, MD
Consultant Pathologist