

Patient Name	RAJENDER 35184	Client	Pushpanjali Hospital (Rewari)	Specimen Received	26/07/2019
Age/Sex	39 YRS/M			Specimen Type	Tissue
Patient ID	011907260261			Collection Date	26/07/2019
Specimen ID	MOLQ/B-1438/19			Report Date	30/07/2019

SURGICAL PATHOLOGY REPORT

Sebaceous cyst scalp

DIAGNOSIS

Fibro Lipoma.

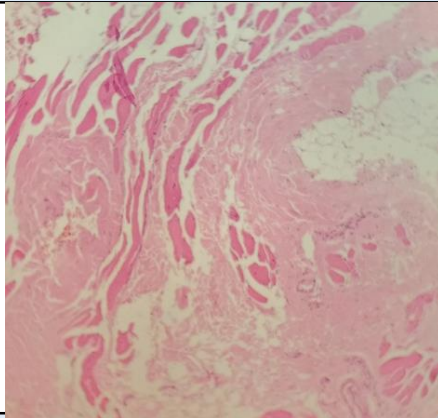

SPECIMEN

Sebaceous cyst scalp

GROSS

Received 4x3cm grayish white tissue piece.

Microscopy

Section examined shows mature adipose cells and fibro collagenous tissue.

Note : All biopsy specimen will be stored for 15 (fifteen)days, block and slides for 5(five) years only from the time of receipt at the laboratory. No request ,for any of the above ,will be entertained after the due date.

Reference

- i) Rosai and Ackerman's Surgical Pathology.
- ii) Modern Surgical Pathology.

Gulshan Yadav, MD
Consultant Pathologist