

<b>Patient Name</b>	FAYAZ AH DAR/NAMBAL	<b>Client</b>	Patients Care Clinical Laboratory, Jammu & Kashmir	<b>Specimen Received</b>	23/07/2019
<b>Age/Sex</b>	28 YRS/M			<b>Specimen Type</b>	Tissue
<b>Patient ID</b>	011907230406			<b>Collection Date</b>	23/07/2019
<b>Specimen ID</b>	MOLQ/B-1415/19			<b>Report Date</b>	30/07/2019

## SURGICAL PATHOLOGY REPORT

Vocal cord nodule

### DIAGNOSIS

**Benign vocal cord nodules.**

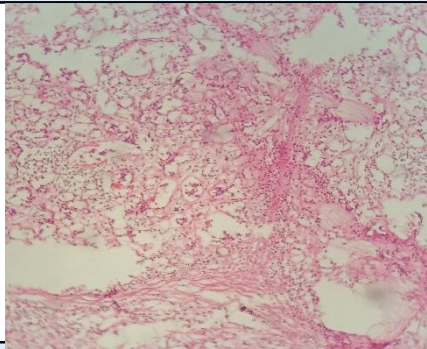

#### SPECIMEN

Vocal cord nodule

#### GROSS

Received multiple grayish white very tiny tissue piece.

#### Microscopy

Section examined shows mucosal lining epithelium small round nucleus fibro collagenous tissue. No granuloma and no malignant cells seen.

**Note :** All biopsy specimen will be stored for 15 (fifteen)days, block and slides for 5(five) years only from the time of receipt at the laboratory. No request ,for any of the above ,will be entertained after the due date.

#### Reference

- i) Rosai and Ackerman's Surgical Pathology.
- ii) Modern Surgical Pathology.

**Gulshan Yadav, MD**  
Consultant Pathologist