

<b>Patient Name</b>	<b>Mr. KHALIDA 10057/KUND</b>	<b>Client</b> Patients Care Clinical Laboratory,	<b>Specimen Received</b>	26/07/2019
<b>Age/Sex</b>	. Years/Male	Jammu & Kashmir	<b>Specimen Type</b>	Tissue
<b>Patient ID</b>	011907250393		<b>Collection Date</b>	26/07/2019
<b>Specimen ID</b>	MOLQ/B-1441/19		<b>Report Date</b>	30/07/2019

## SURGICAL PATHOLOGY REPORT

Fibroadenoma right breast.

### DIAGNOSIS

**Gynecomastia**

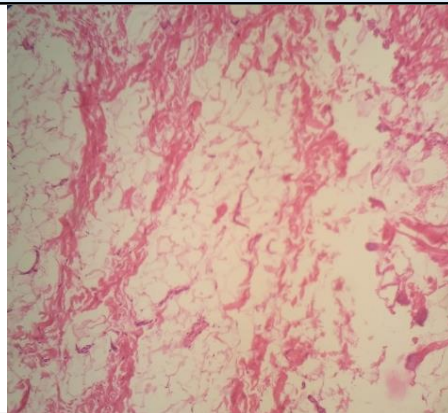

#### SPECIMEN

Fibroadenoma right breast.

#### GROSS

Received 3x3cm yellowish tissue piece.

#### Microscopy

- Section examined shows few ductal cells with mature adipose cells and blood vessels.  
No granuloma and no malignant cells seen.
- Note** : All biopsy specimen will be stored for 15 (fifteen)days, block and slides for 5(five) years only from the time of receipt at the laboratory. No request ,for any of the above ,will be entertained after the due date.

#### Reference

- Rosai and Ackerman's Surgical Pathology.
- Modern Surgical Pathology.

**Gulshan Yadav, MD**  
Consultant Pathologist