Patient Name Age/Sex Patient ID Specimen ID Ms. SHAMEEMA 3564 TUJAR 46 Years/Female 011907250371 MOLQ/B-1430-19

Client Name:

Apollo Laboratories CC, Jammu & Kashmir Specimen Received2Specimen TypeTCollection Date2Report Date2

SURGICAL PATHOLOGY REPORT

Right Breast

DIAGNOSIS

Benign Breast Lesion

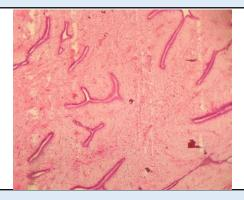

SPECIMEN Right Breast **GROSS** Received 3x2.5cm Greyish white Tissue Piece.

Microscopy

- Section examined shows mature adipose cells ducts cells surrounded by fibro collagenous tissue.
- 2. No granuloma and no malignant cells seen.

Note : All biopsy specimen will be stored for 15 (fifteen)days, block and slides for 5(five) years only from the time of receipt at the laboratory. No request ,for any of the above ,will be entertained after the due date.

Reference

- i) Rosai and Ackerman's Surgical Pathology.
- ii) Modern Surgical Pathology.

Gulshan Yadav, MD Consultant Pathologist

Report generated at MolQ Laboratory, Gurgaon