

Patient Name	Master. HARVANSH	Client Name	Shri Balaji Multispeciality Hospital-Gurgaon	Specimen Received	24-Jul-2019
Age/Sex	08 Years/Male			Specimen Type	Tissue
Patient ID	011907240210			Collection Date	24-Jul-2019
Specimen ID	MOLQ/B-1418-19			Report Date	28-Jul-2019

SURGICAL PATHOLOGY REPORT

Tonsillectomy

DIAGNOSIS

Tonsillitis

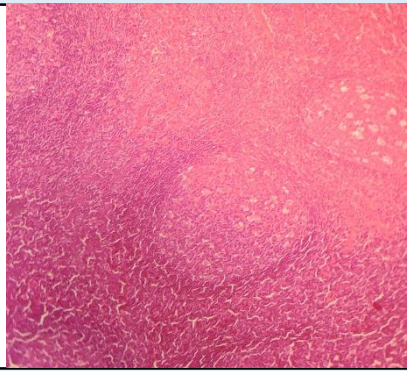

SPECIMEN

Tonsillectomy

GROSS

Received two grayish white tissue piece measuring 1.9x2.5, 2.5x2.4cm

Microscopy

1. Section examined shows squamous lining epithelium with round to oval nucleus and lymphoid follicle.
2. No granuloma and no malignant cells.

Note : All biopsy specimen will be stored for 15 (fifteen)days, block and slides for 5(five) years only from the time of receipt at the laboratory. No request ,for any of the above ,will be entertained after the due date.

Reference

- i) Rosai and Ackerman's Surgical Pathology.
- ii) Modern Surgical Pathology.

Gulshan Yadav, MD
Consultant Pathologist