

Patient Name Mr. JASHBIR
Age/Sex 40 Years/Male
Patient ID 011907240209
Specimen ID MOLQ/B-1417-19

Client Name Shri Balaji Multispeciality
Hospital-Gurgaon

Specimen Received 24-Jul-2019
Specimen Type Tissue
Collection Date 24-Jul-2019
Report Date 28-Jul-2019

SURGICAL PATHOLOGY REPORT

Cyst

DIAGNOSIS

Benign Keratogenous Cyst.

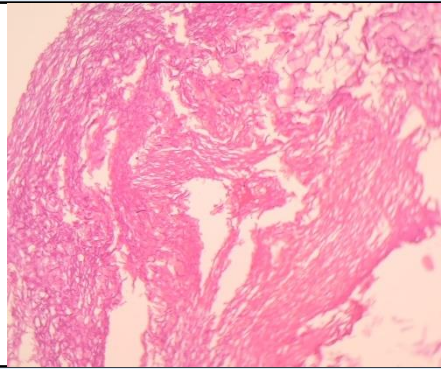

SPECIMEN

Cyst

GROSS

Received 1x1cm greyish white tissue piece.

Microscopy

1. Section examined shows squamous lining epithelium with keratin flakes.
2. No granuloma and no malignant cells seen.

Note : All biopsy specimen will be stored for 15 (fifteen)days, block and slides for 5(five) years only from the time of receipt at the laboratory. No request ,for any of the above ,will be entertained after the due date.

Reference

- i) Rosai and Ackerman's Surgical Pathology.
- ii) Modern Surgical Pathology.



Gulshan Yadav, MD
Consultant Pathologist