

Patient Name Miss. SIRSTHI
Age/Sex 19 Years/Female
Patient ID 011907220104
Specimen ID MOLQ/B-1404-19

Client Name Civil Hospital Sec-10,
Gurgaon

Specimen Received 22-Jul-2019
Specimen Type Tissue
Collection Date 22-Jul-2019
Report Date 28-Jul-2019

SURGICAL PATHOLOGY REPORT

Lipoma

DIAGNOSIS

Lipoma

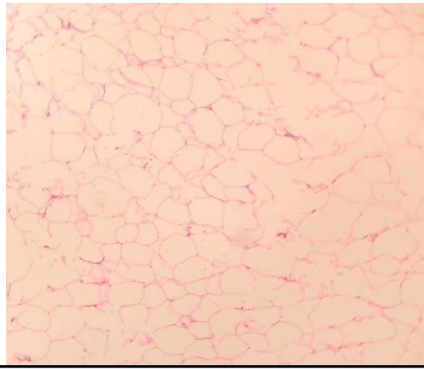

SPECIMEN

Lipoma

GROSS

Received 8x6.8cm long yellowish tissue piece.


Microscopy

1. Section examined shows fibro collagenous tissue, blood vessels, mature adipose cells and few inflammatory cells.

Note : All biopsy specimen will be stored for 15 (fifteen)days, block and slides for 5(five) years only from the time of receipt at the laboratory. No request ,for any of the above ,will be entertained after the due date.

Reference

- i) Rosai and Ackerman's Surgical Pathology.
- ii) Modern Surgical Pathology.



Gulshan Yadav, MD
Consultant Pathologist