

Patient Name	Mr.FAIZANAHMAD/KULGAM	Client	Patients Care Clinical Laboratory,	Specimen Received	21/07/2019
Age/Sex	12 Years/Male		Jammu & Kashmir	Specimen Type	Tissue
Patient ID	011907210137			Collection Date	21/07/2019
Specimen ID	MOLQ/B-1402/19			Report Date	26/07/2019

SURGICAL PATHOLOGY REPORT

Mastoid tissue

DIAGNOSIS

Chronic inflammation and granulation tissue.

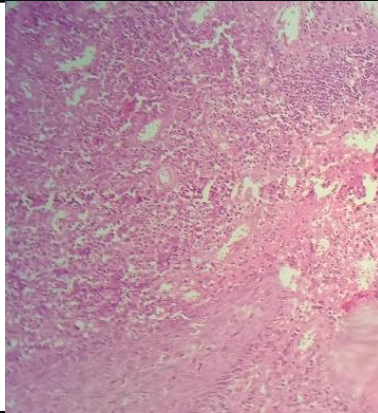

SPECIMEN

Mastoid tissue

GROSS

Received multiple grayish white tissue piece.

Microscopy

1. Section examined shows fibro collagenous tissue and inflammatory cells (lymphocytes polymorphs, plasma cells) budding capillaries and haemorrhagic area and osteoid formation.

Note : All biopsy specimen will be stored for 15 (fifteen)days, block and slides for 5(five) years only from the time of receipt at the laboratory. No request ,for any of the above ,will be entertained after the due date.

Reference

- i) Rosai and Ackerman's Surgical Pathology.
- ii) Modern Surgical Pathology.

Gulshan Yadav, MD
Consultant Pathologist