

Patient Name	MASROOFA /BRAKPORA	Client Name	Patients Care Clinical	Specimen Received	21/07/19
Age/Sex	30 YRS/F		Laboratory, Jammu & Kashmir	Specimen Type	Tissue
Patient ID	011907210133			Collection Date	21/07/19
Specimen ID	MOLQ/B-1400/19			Report Date	26/07/19

SURGICAL PATHOLOGY REPORT

Gall bladder

DIAGNOSIS

CHOLECYSTITIS AND CHOLELITHIASIS.

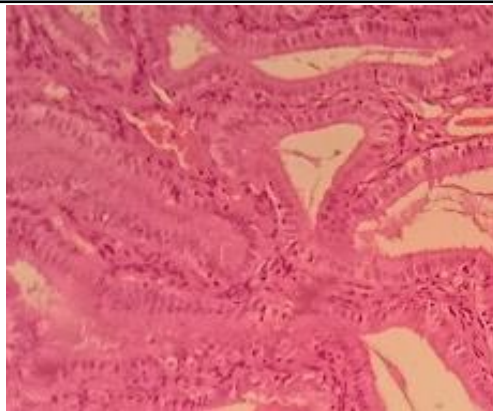

SPECIMEN

Gall bladder

GROSS

Received 7.1x2.8cm long gall bladder wall thickened 0.7cm. Cut section shows stones.

Microscopy

Section examined shows autolytic changes with ulcerative mucosa and rokitansky aschoff sinus (irregularly shaped tubular structures lined by cuboidal lining epithelium with round to oval nucleus) with fibro collagenous tissue and inflammatory cells (lymphocytes).

Note : All biopsy specimen will be stored for 15 (fifteen)days, block and slides for 5(five) years only from the time of receipt at the laboratory. No request ,for any of the above ,will be entertained after the due date.

Reference

- i) Rosai and Ackerman's Surgical Pathology.
- ii) Modern Surgical Pathology.

A handwritten signature in black ink, appearing to read 'Gulshan', written over a light blue rectangular background.

**Gulshan Yadav, MD
Consultant Pathologist**