

Patient Name	Mr. AAYSH	Client	Civil Hospital Sec-10	Specimen Received	20/07/2019
Age/Sex	13 Years/Male			Specimen Type	Tissue
Patient ID	011907200288			Collection Date	20/07/2019
Specimen ID	MOLQ/B-1391/19			Report Date	25/07/2019

SURGICAL PATHOLOGY REPORT

Gynecomastia

DIAGNOSIS

Gynecomastia

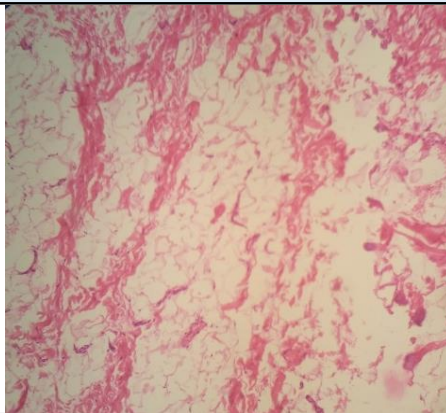

SPECIMEN

Gynecomastia

GROSS

Received 5.4x5cm grayish white tissue piece.

Microscopy

- Section examined shows few ductal cells with mature adipose cells and blood vessels.
No granuloma and no malignant cells seen.
- Note :** All biopsy specimen will be stored for 15 (fifteen)days, block and slides for 5(five) years only from the time of receipt at the laboratory. No request ,for any of the above ,will be entertained after the due date.

Reference

- Rosai and Ackerman's Surgical Pathology.
- Modern Surgical Pathology.

Gulshan Yadav, MD
Consultant Pathologist