

Patient Name	Mr. IMTIYAZ AHMAD	Client	A-One Collection Centre,	Specimen Received	21/07/2019
Age/Sex	35 Years/Male		Jammu & Kashmir	Specimen Type	Tissue
Patient ID	041907210021			Collection Date	21/07/2019
Specimen ID	MOLQ/B-1398/19			Report Date	24/07/2019

SURGICAL PATHOLOGY REPORT

Hemorrhagic chest swelling.

DIAGNOSIS

Benign hyperkeratotic lesion.

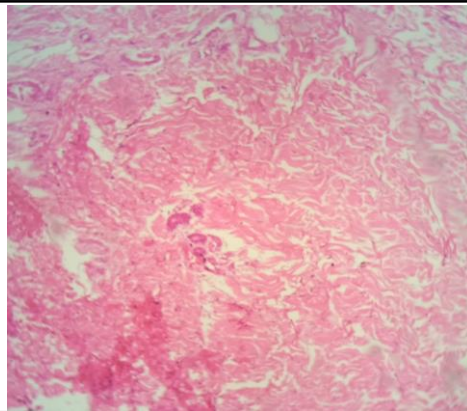

SPECIMEN

Hemorrhagic chest swelling.

GROSS

Received 1x1cm greyish white tissue piece.

Microscopy

- Section examined shows squamous lining epithelium small round to oval nucleus with hyperkeratosis and parakeratosis. Deeper tissue shows fibro collagenous tissue, inflammatory cells. No granuloma and no malignant cells.

Note : All biopsy specimen will be stored for 15 (fifteen)days, block and slides for 5(five) years only from the time of receipt at the laboratory. No request ,for any of the above ,will be entertained after the due date.

Reference

- Rosai and Ackerman's Surgical Pathology.
- Modern Surgical Pathology.

Gulshan Yadav, MD
Consultant Pathologist