

Patient Name	Mrs. RAFIYA/SHAAR	Client	A-One Collection Centre, Jammu & Kashmir	Specimen Received	18/07/2019
Age/Sex	26 Years/Female			Specimen Type	Tissue
Patient ID	041907170012			Collection Date	18/07/2019
Specimen ID	MOLQ/B-1384/19			Report Date	24/07/2019

SURGICAL PATHOLOGY REPORT

Uterine fibroid

DIAGNOSIS

Leiomyoma

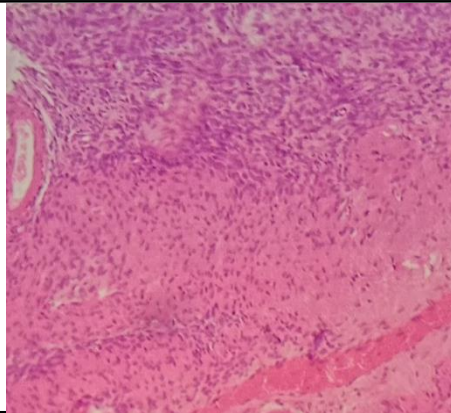

SPECIMEN

Uterine fibroid

GROSS

Received 3.2x2.3cm grayish white tissue piece.


Microscopy

1. Section examined shows muscle bundles, oval nucleus.

Note : All biopsy specimen will be stored for 15 (fifteen)days, block and slides for 5(five) years only from the time of receipt at the laboratory. No request ,for any of the above ,will be entertained after the due date.

Reference

- i) Rosai and Ackerman's Surgical Pathology.
- ii) Modern Surgical Pathology.



Gulshan Yadav, MD
Consultant Pathologist