

Patient Name	Ms. YASMEENA/W/O:SHABIR AHMAD/BALHAMA	Client	A-One Collection Centre, Jammu & Kashmir	Specimen Received	16/07/2019
Age/Sex	28 Years/Female			Specimen Type	Tissue
Patient ID	041907150033			Collection Date	16/07/2019
Specimen ID	MOLQ/B-1347-19			Report Date	24/07/2019

SURGICAL PATHOLOGY REPORT

MYOMACTOMY

DIAGNOSIS

LEIOMYOMA

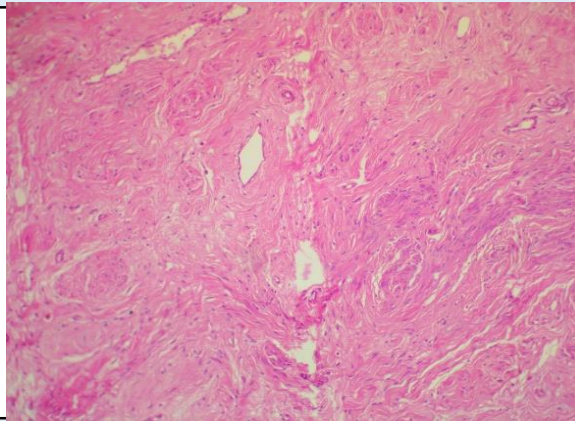

SPECIMEN

MYOMACTOMY

GROSS

Received 5x3.5 cm greyish white tissue piece.

Microscopy

- Section examined shows interlacing muscle bundles with oval nucleus.
No granuloma seen. No malignant cells seen.

Note : All biopsy specimen will be stored for 15 (fifteen)days, block and slides for 5(five) years only from the time of receipt at the laboratory. No request ,for any of the above ,will be entertained after the due date.

Reference

- Rosai and Ackerman's Surgical Pathology.
- Modern Surgical Pathology.

Gulshan Yadav, MD
Consultant Pathologist