

Patient Name	Mr. SATPAL	Client	Chirag Diagnostics	Specimen Received	20/07/2019
Age/Sex	53 Years/Male			Specimen Type	Tissue
Patient ID	011907200014	Ref. Doctor	DR S M MAQBOOL MS	Collection Date	20/07/2019
Specimen ID	MOLQ/B-1385/19			Report Date	24/07/2019

SURGICAL PATHOLOGY REPORT

Soft tissue lump right shoulder.

DIAGNOSIS

Fibro lipoma

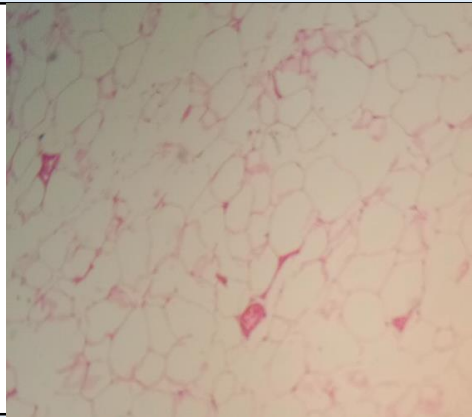

SPECIMEN

Soft tissue lump right shoulder.

GROSS

Received 1x1 cm grayish white tissue piece.

Microscopy

- Section examined shows fibro collagenous tissue, blood vessels, mature adipose cells and few inflammatory cells.

Note : All biopsy specimen will be stored for 15 (fifteen)days, block and slides for 5(five) years only from the time of receipt at the laboratory. No request ,for any of the above ,will be entertained after the due date.

Reference

- Rosai and Ackerman's Surgical Pathology.
- Modern Surgical Pathology.

Gulshan Yadav, MD
Consultant Pathologist