

<b>Patient Name</b>	<b>Mr. SATPAL</b>	<b>Client</b>	Chirag Diagnostics	<b>Specimen Received</b>	20/07/2019
<b>Age/Sex</b>	53 Years/Male			<b>Specimen Type</b>	Tissue
<b>Patient ID</b>	011907200014	<b>Ref. Doctor</b>	DR S M MAQBOOL MS	<b>Collection Date</b>	20/07/2019
<b>Specimen ID</b>	MOLQ/B-1385/19			<b>Report Date</b>	24/07/2019

## SURGICAL PATHOLOGY REPORT

Soft tissue lump right shoulder.

### DIAGNOSIS

**Fibrolipoma**

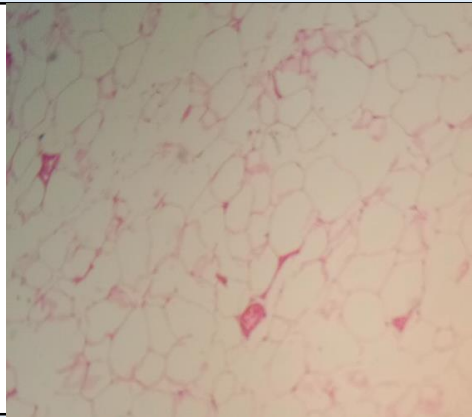

#### SPECIMEN

Soft tissue lump right shoulder.

#### GROSS

Received 1x1 cm grayish white tissue piece.

#### Microscopy

- Section examined shows fibro collagenous tissue, blood vessels, mature adipose cells and few inflammatory cells.

**Note :** All biopsy specimen will be stored for 15 (fifteen)days, block and slides for 5(five) years only from the time of receipt at the laboratory. No request ,for any of the above ,will be entertained after the due date.

#### Reference

- Rosai and Ackerman's Surgical Pathology.
- Modern Surgical Pathology.

**Gulshan Yadav, MD**  
**Consultant Pathologist**