

Patient Name	MUSHTOQ AH NILLOW	Client Name	Hi Tec Health Care,	Specimen Received	16-Jul-2019
Age/Sex	48 YRS/M		Kulgam, Jammu & Kashmir	Specimen Type	Tissue
Patient ID	011907160488	Client Code	MolQ1703P	Collection Date	16-Jul-2019
Specimen ID	MOLQ/B-1351/19			Report Date	20-Jul-2019

SURGICAL PATHOLOGY REPORT

Lipoma upper side neck

DIAGNOSIS

Lipoma

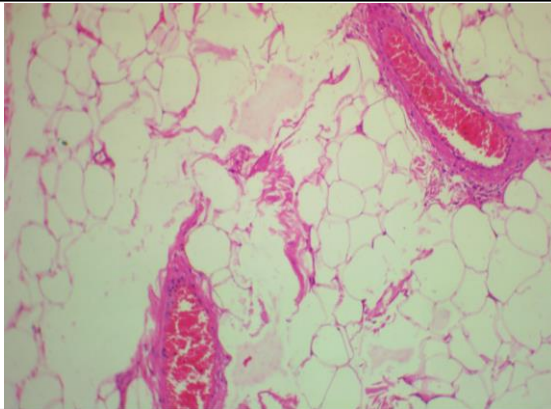

SPECIMEN

Lipoma upper side neck

GROSS

Received 13x11.5cm yellowish tissue piece.

Microscopy

Section examined shows mature adipose cells blood vessels, fibro collagenous tissue.

Note : All biopsy specimen will be stored for 15 (fifteen)days, block and slides for 5(five) years only from the time of receipt at the laboratory. No request ,for any of the above ,will be entertained after the due date.

Reference

- i) Rosai and Ackerman's Surgical Pathology.
- ii) Modern Surgical Pathology.

Gulshan Yadav, MD
Consultant Pathologist