

Patient Name	Mrs. SOMERI	Client Name	Global Diagnostic Center, Tauru	Specimen Received	16-Jul-2019
Age/Sex	85 Years/Female			Specimen Type	Tissue
Patient ID	011907160290	Client Code	MolQ1703P	Collection Date	16-Jul-2019
Specimen ID	MOLQ/B-1353/19			Report Date	20-Jul-2019

SURGICAL PATHOLOGY REPORT

Dead skin muscles of right thumb of right lag.

DIAGNOSIS

Chronic inflammation with granulation tissue.

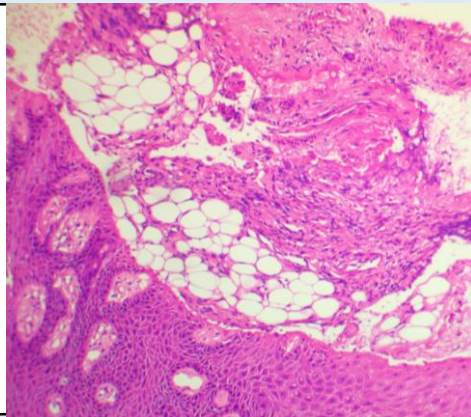

SPECIMEN

Dead skin muscles of right thumb of Right lag.

GROSS

Received multiple grayish white tissue piece.

Microscopy

Section examined shows squamous lining epithelium with hyperkeratosis and parakeratosis. Deeper tissue shows fibro collagenous cells, blood vessels, mononuclear inflammatory (plasma cells, lymphocytes).

No granuloma and no malignant cells seen.

Note : All biopsy specimen will be stored for 15 (fifteen)days, block and slides for 5(five) years only from the time of receipt at the laboratory. No request ,for any of the above ,will be entertained after the due date.

Reference

- i) Rosai and Ackerman's Surgical Pathology.
- ii) Modern Surgical Pathology.

Gulshan Yadav, MD
Consultant Pathologist