

Patient Name	Mrs. NIRMLA DEVI	Client Name	Accurate Path (C), Agra	Specimen Received	14/07/2019
9829Age/Sex	21 Years/Female			Specimen Type	Tissue
Patient ID	011907140019			Collection Date	14/07/2019
Specimen ID	MOLQ/B-1337/19			Report Date	17/07/2019

SURGICAL PATHOLOGY REPORT

Ectopic pregnancy

DIAGNOSIS

Ectopic pregnancy.

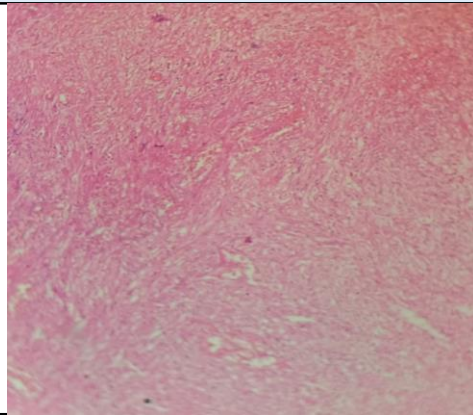

SPECIMEN

Ectopic pregnancy

GROSS

Received three grayish white tissue piece measuring 3c2,2x2.5,1x2cm with blood clot.

Microscopy

- Section examined shows large number of blood clot with tubal lining epithelium. No trophoblastic cells and no villi seen.

Note : All biopsy specimen will be stored for 15 (fifteen)days, block and slides for 5(five) years only from the time of receipt at the laboratory. No request ,for any of the above ,will be entertained after the due date.

Reference

- Rosai and Ackerman's Surgical Pathology.
- Modern Surgical Pathology.

Gulshan Yadav, MD
Consultant Pathologist