

Patient Name	Mr. BHARAT YADAV	Client	Arban Hospital	Specimen Received	13/07/19
Age/Sex	22 Years/Male			Specimen Type	Tissue
Patient ID	011907130268			Collection Date	13/07/19
Specimen ID	MOLQ/B-1334/19			Report Date	17/07/19

SURGICAL PATHOLOGY REPORT Pilonidal

DIAGNOSIS

Non specific inflammation.

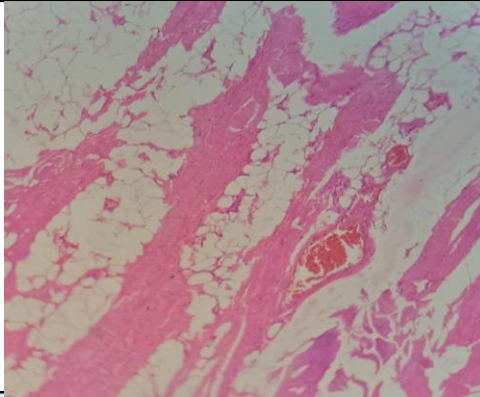

SPECIMEN
Pilonidal

GROSS
Received 1x1.5cm grayish white tissue piece with skin.

Microscopy

Section examined shows squamous lining epithelium with mild hyperkeratosis, deeper tissue, fibro collagenous tissue, blood vessels, mature adipose cells with inflammatory cells.

Note : All biopsy specimen will be stored for 15 (fifteen)days, block and slides for 5(five) years only from the time of receipt at the laboratory. No request ,for any of the above ,will be entertained after the due date.

Reference

- i) Rosai and Ackerman's Surgical Pathology.
- ii) Modern Surgical Pathology.


Gulshan Yadav, MD
Consultant Pathologist