

Patient Name	Mr. KESER AHMAD PADDER	Client Name	Patients Care Clinical	Specimen Received	11/07/19
Age/Sex	.. Years/Male		Laboratory, Jammu & Kashmir	Specimen Type	Tissue
Patient ID	011907110408			Collection Date	11/07/19
Specimen ID	MOLQ/B-1324/19			Report Date	15/07/19

SURGICAL PATHOLOGY REPORT

Appendix

DIAGNOSIS

ACUTE APPENDICITIS

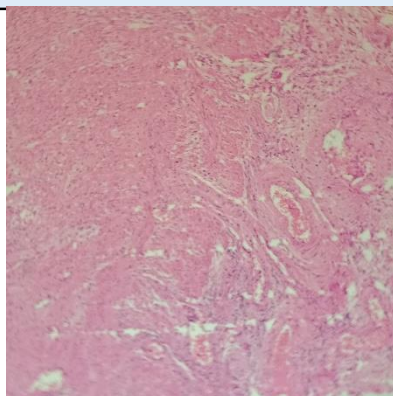

SPECIMEN

Appendix

GROSS

Received 2.1x1.2cm long greyish white tissue piece.

Microscopy

Section examined shows lymphoid follicles with ulcerative mucosa. Deeper tissue shows inflammatory cells (polymorphs and lymphocytes). No granuloma seen. No malignant cells seen.

Note : All biopsy specimen will be stored for 15 (fifteen) days, block and slides for 5 (five) years only from the time of receipt at the laboratory. No request ,for any of the above ,will be entertained after the due date.

Reference

- i) Rosai and Ackerman's Surgical Pathology.
- ii) Modern Surgical Pathology.

Gulshan Yadav, MD
Consultant Pathologist