

**Patient Name** AADESH TYAGI  
**Age/Sex** 33 YRS/M  
**Patient ID** 011907090157  
**Specimen ID** MOLQ/B-1300/19

**Client Name** Vedic Hospital

**Specimen Received** 09/07/2019  
**Specimen Type** Tissue  
**Collection Date** 09/07/2019  
**Report Date** 12/07/2019

## SURGICAL PATHOLOGY REPORT

Gall Bladder

### DIAGNOSIS

**CHOLECYSTITIS AND CHOLELITHIASIS.**

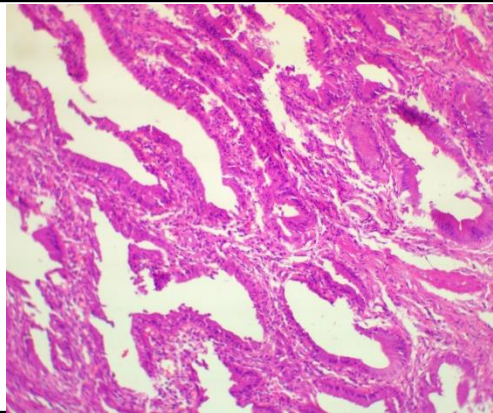

### SPECIMEN

Gall Bladder

### GROSS

Received 6.8x3.4cm long gall bladder. Cut section shows stones.

### Microscopy

1. Section examined shows ulcerative mucosa and Rokitansky-Aschoff sinuses (irregularly shaped tubular structures lined by cuboidal lining epithelium with round to oval nucleus) with fibro collagenous tissue and inflammatory cells (lymphocytes).

**Note :** All biopsy specimen will be stored for 15 (fifteen) days, block and slides for 5 (five) years only from the time of receipt at the laboratory. No request, for any of the above, will be entertained after the due date.

### Reference

- i) Rosai and Ackerman's Surgical Pathology.
- ii) Modern Surgical Pathology.

A handwritten signature in black ink, appearing to read 'Gulshan', written over a light blue rectangular background.

**Gulshan Yadav, MD**  
**Consultant Pathologist**