

Patient Name	TABASU / KURAG	Client Name	Tantray Labs, Jammu & Kashmir	Specimen Received	07/07/2019
Age/Sex	22 YRS/F			Specimen Type	Tissue
Patient ID	011907060273			Collection Date	07/07/2019
Specimen ID	MOLQ/B-1286/19			Report Date	12/07/2019

SURGICAL PATHOLOGY REPORT

Right breast

DIAGNOSIS

Benign Breast Lesion.

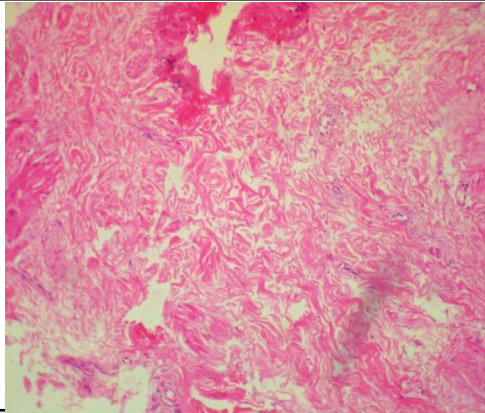

SPECIMEN

Right breast

GROSS

Received 1x1cm grayish white tissue piece

Microscopy

- Section examined shows fibro collagenous tissue blood vessels ducts lined by cuboidal cells with round nucleus.

Note : All biopsy specimen will be stored for 15 (fifteen)days, block and slides for 5(five) years only from the time of receipt at the laboratory. No request ,for any of the above ,will be entertained after the due date.

Reference

- Rosai and Ackerman's Surgical Pathology.
- Modern Surgical Pathology.

**Gulshan Yadav, MD
Consultant Pathologist**