

Patient Name	KOMAL	Client Name	MolQ Collection Centre	Specimen Received	07/07/19
Age/Sex	35 YRS/F		CSK Hospita, Sohna	Specimen Type	Tissue
Patient ID	011907070239			Collection Date	07/07/19
Specimen ID	MOLQ/B-1289/19			Report Date	11/07/19

SURGICAL PATHOLOGY REPORT

Piece of blood clot

DIAGNOSIS

Ectopic Pregnancy.

Kindly co-relate clinically and radiologically.

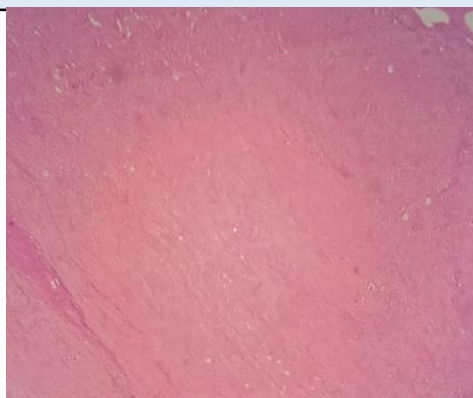

SPECIMEN

Piece of blood clot

GROSS

Received 5x2.8cm grayish white tissue piece with blood clot.

Microscopy

Section examined shows blood clot surrounding tissue no trophoblastic cells and no villi seen..

Note : All biopsy specimen will be stored for 15 (fifteen)days, block and slides for 5(five) years only from the time of receipt at the laboratory. No request ,for any of the above ,will be entertained after the due date.

Reference

- i) Rosai and Ackerman's Surgical Pathology.
- ii) Modern Surgical Pathology.

Gulshan Yadav, MD
Consultant Pathologist