

Patient Name	MASRAT/LETRABAL PAMPORE	Client	A-One Collection Centre, Jammu & Kashmir	Specimen Received	04/07/19
Age/Sex	30 YRS/F			Specimen Type	Tissue
Patient ID	041907040006			Collection Date	04/07/19
Specimen ID	MOLQ/B-1271/19			Report Date	09/07/19

SURGICAL PATHOLOGY REPORT

Missed abortion

DIAGNOSIS

Product of conception.

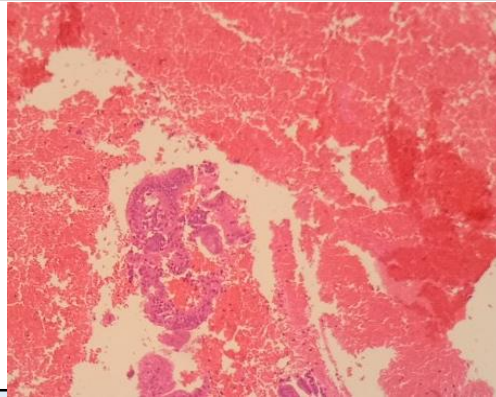

SPECIMEN

Missed abortion

GROSS

Received multiple grayish white tissue piece with blood clot.

Microscopy

Section examined shows trophoblastic cells and blood clot no billi seen. Section also shows decidual cells.

Note : All biopsy specimen will be stored for 15 (fifteen)days, block and slides for 5(five) years only from the time of receipt at the laboratory. No request ,for any of the above ,will be entertained after the due date.

Reference

- Rosai and Ackerman's Surgical Pathology.
- Modern Surgical Pathology.


Gulshan Yadav, MD
Consultant Pathologist