

Patient Name	ANIS HYDER	Client	A-One Collection Centre, Jammu & Kashmir	Specimen Received	03/07/19
Age/Sex	10 YRS/M			Specimen Type	Tissue
Patient ID	041907030021			Collection Date	03/07/19
Specimen ID	MOLQ/B-1262/19			Report Date	09/07/19

SURGICAL PATHOLOGY REPORT Neck swelling

DIAGNOSIS

Benign Cystic Lesion

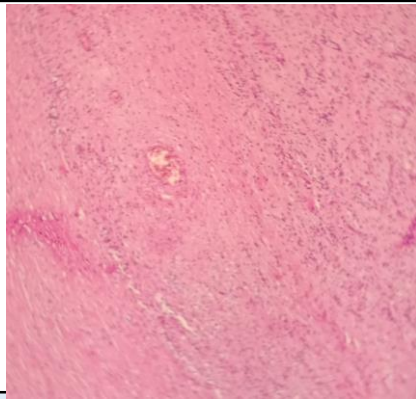

SPECIMEN

Neck swelling

GROSS

Received autolyzed 1x0.5cm grayish white tissue piece.

Microscopy

Section examined shows fibro collagenous tissue in bundles and nerves cells and blood vessels.

Note : All biopsy specimen will be stored for 15 (fifteen)days, block and slides for 5(five) years only from the time of receipt at the laboratory. No request ,for any of the above ,will be entertained after the due date.

Reference

- i) Rosai and Ackerman's Surgical Pathology.
- ii) Modern Surgical Pathology.


Gulshan Yadav, MD
Consultant Pathologist