

Patient Name	MURTI	Client	Aravali Hospital	Specimen Received	02/07/19
Age/Sex	53 YRS/F			Specimen Type	Tissue
Patient ID	011907020281			Collection Date	02/07/19
Specimen ID	MOLQ/B-1261/19			Report Date	08/07/19

SURGICAL PATHOLOGY REPORT Uterus with Cervix

DIAGNOSIS

Leiomyoma

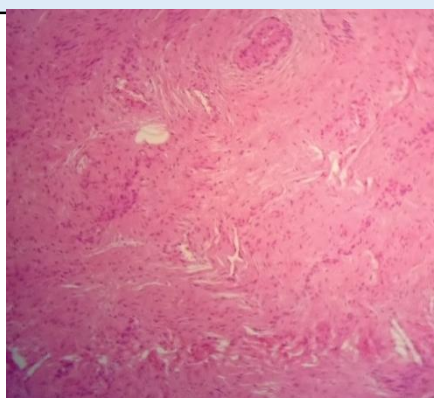

SPECIMEN

Uterus with Cervix

GROSS

Received 8x7x6cm cm uterus with cervix with unilateral adnexa. Cut section shows multiple fibroid measuring 4.2x6,1.5x2cm. Obliterating endometrial cavity Ovary size 2x2 cm, 2x2 cm.

Microscopy

Section examined shows

- 1) Myometrium with muscle bundles
- 2) Cervix with mononuclear inflammatory cells
- 3) Fibroid with interlacing muscle bundles
- 4) Ovary with simple cyst and tube unremarkable

Note : All biopsy specimen will be stored for 15 (fifteen) days, block and slides for 5 (five) years only from the time of receipt at the laboratory. No request ,for any of the above ,will be entertained after the due date.

Reference

- i) Rosai and Ackerman's Surgical Pathology.
- ii) Modern Surgical Pathology.

Gulshan Yadav, MD
Consultant Pathologist