

Patient Name	Mrs. KOSHALIYA W/O VINOD	Client Lalita Memorial Hospital Pvt. Ltd.	Specimen Received	30/06/19
Age/Sex	35 Years/Female	(Rewari)	Specimen Type	Tissue
Patient ID	011906300242		Collection Date	30/06/19
Specimen ID	MOLQ/B-1239/19		Report Date	08/07/19

SURGICAL PATHOLOGY REPORT Endometrium

DIAGNOSIS

Kindly co-relate clinically.

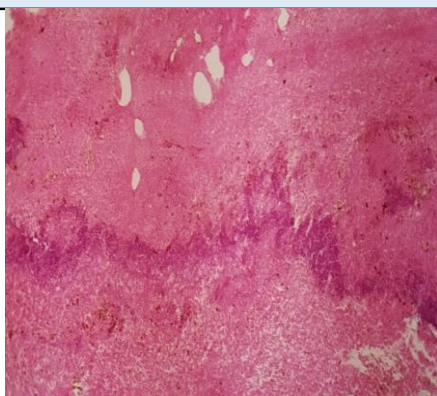

SPECIMEN

Endometrium

GROSS

Received multiple grayish white tissue piece.

Microscopy

Scanty cellularity section shows RBCs and occasional stromal cells no endometrial glands seen.

Note : All biopsy specimen will be stored for 15 (fifteen)days, block and slides for 5(five) years only from the time of receipt at the laboratory. No request ,for any of the above ,will be entertained after the due date.

Reference

- i) Rosai and Ackerman's Surgical Pathology.
- ii) Modern Surgical Pathology.

Gulshan Yadav, MD
Consultant Pathologist